

# Richard M.

- 37 YOM
- Being treated for HBP with Amlodipine (calcium channel blocker). Sulfa Allergy.
- Interested in correcting recession and preventing further recession of Mandibular canines. No reported sensitivity.





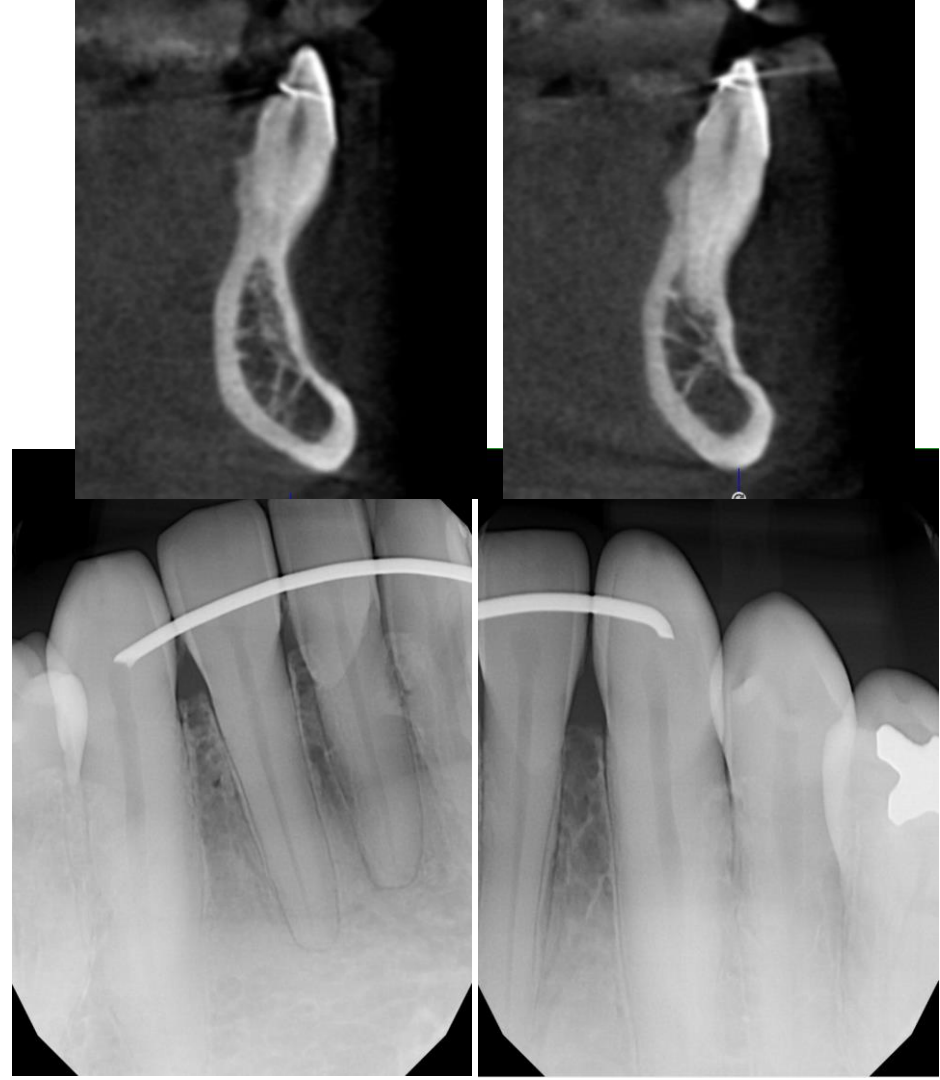

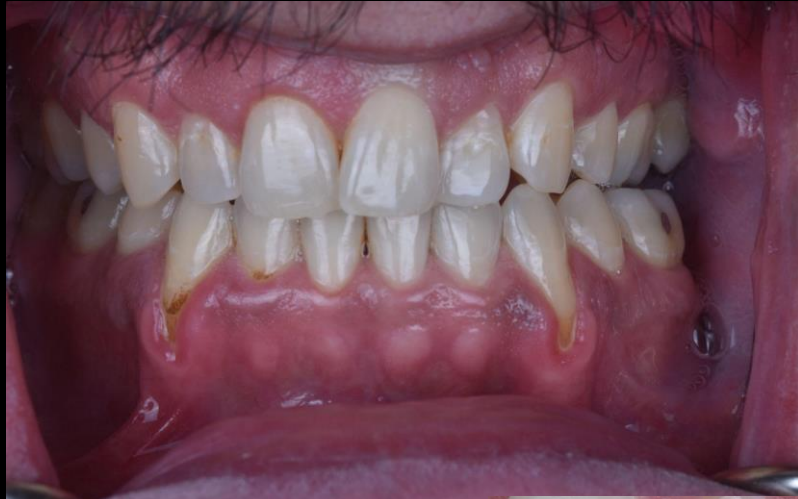

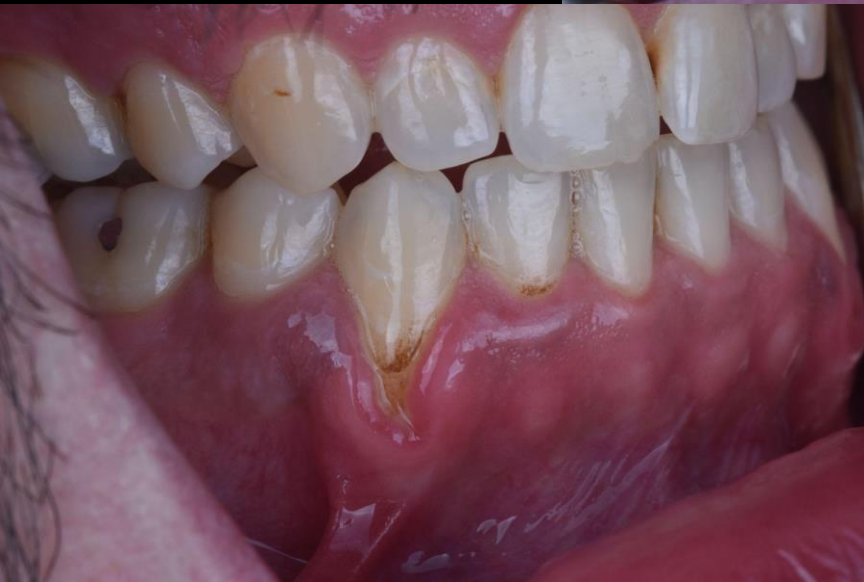

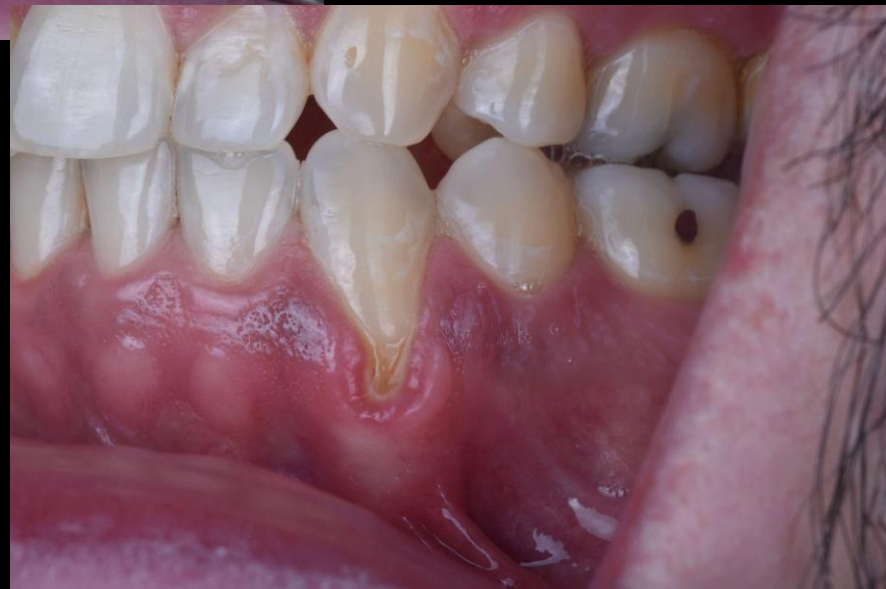

# Clinical Options

- FGG
- CTG with tunneling from gingival margin
- CTG with distant incision (Vista/MOCA)
- Rotational Pedicle Flap
- CTG / Allograft splitmouth

